## **COVID-19 Lung Pathology: Autopsy Findings**

## Moeza Ali<sup>1</sup>, Ahsan Irfan<sup>2</sup>

## *How to Cite This:*

Ali M, Irfan A. COVID-19 lung pathology – autopsy findings. Biomedica. 2020; 36 (COVID19-S2): 106.

- Dr. Moeza Ali, PGR III, Internal Medicine. Pulmonology Department, Sheikh Zayed Hospital, Lahore -Pakistan.
  Ahsan Irfan, Senior Registrar. Pulmonology Department
- Sheikh Zayed Hospital, Lahore-Pakistan.

Correspondence to: Dr. Moeza Ali, PGR III, Internal Medicine, Pulmonology, Sheikh Zayed Hospital, Lahore -Pakistan Email: mmali.212@gmail.com

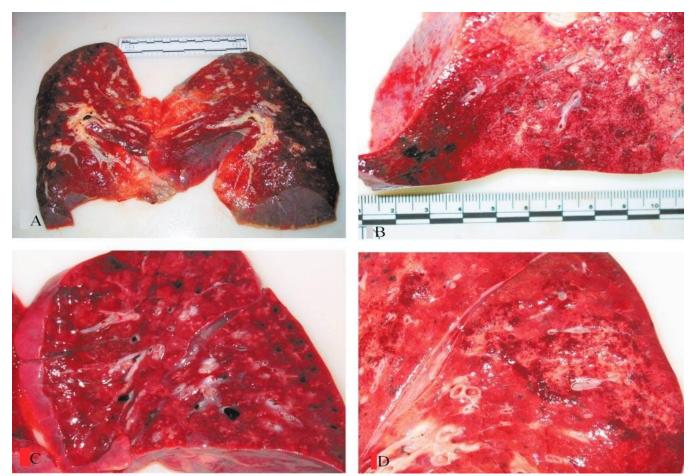

Fig.1: Gross appearance of lung with diffuse alveolar damage from Severe Acute Respiratory Syndrome Coronavirus -2 (SARS-COV-2) and non-SARS cases at autopsy. A, SARS-COV-2 lung showing reddish, meaty appearance with poor aeration. B, SARS -COV-2 lung showing a grayish, solid, meaty appearance with hemorrhagic infarct. C, Adenovirus pneumonia, showing small, pale nodules distributed diffusely through the lung parenchyma. D, Streptococcal pneumonia, with a septic infarct.

## REFERENCES

1. Autopsy case series. Lancet Respir Med. 2020; Apr. 18 [Epub ahead of print].